CASO 1

- Bambino, 7 anni.
- Riscontro occasionale da qualche settimana di fremito in regione auricolare sinistra
- APP: non storia di traumi o infezioni recenti
- APR: pervietà di dotto arterioso di Botallo trattato con chiusura percutanea nel Febbraio 2017

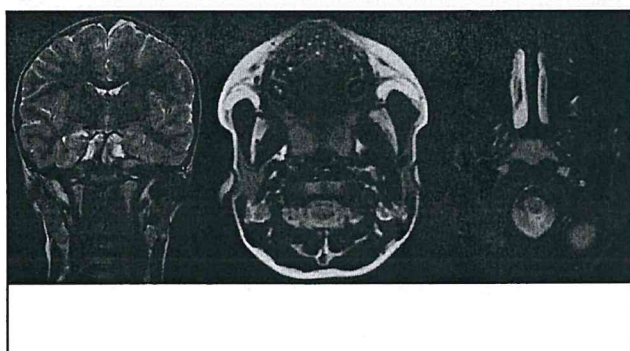

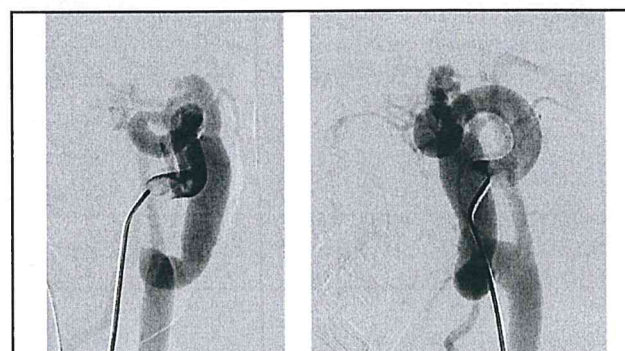

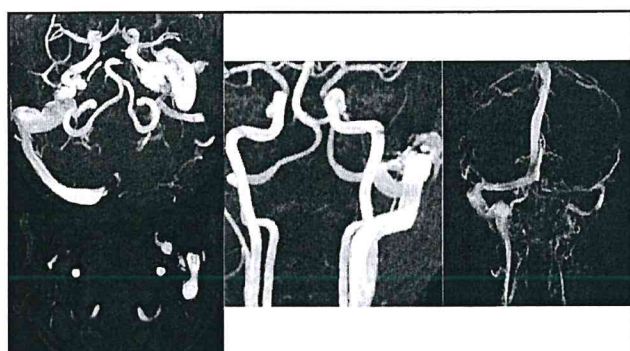

Handwritten signature and initials.

PROVA NON ESTRATTA N. 1

GABRIELE VIVACCI

9/7/11



CASO 2

Storia clinica

- Maschio di 70 anni
- Esordio nel 2010 con diplopia improvvisa (pregressi episodi simili), interpretato di natura vascolare → ASA
- Nel 2016 affaticamento nel cammino con lieve dispnea
- 2020 EMG: probabile quadro multineuropatico agli arti inferiori

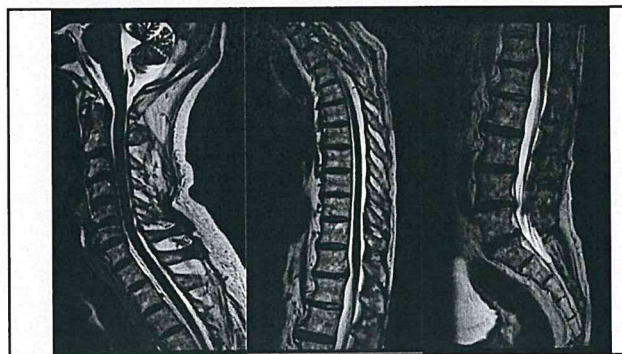

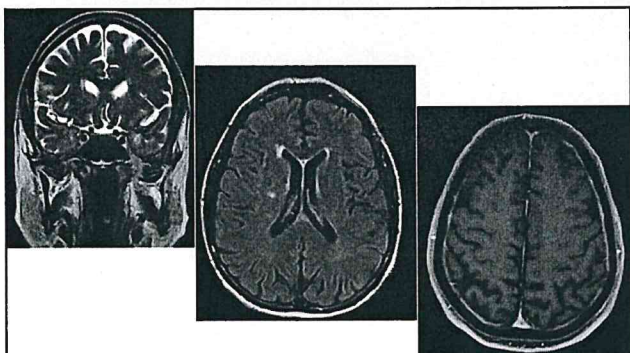

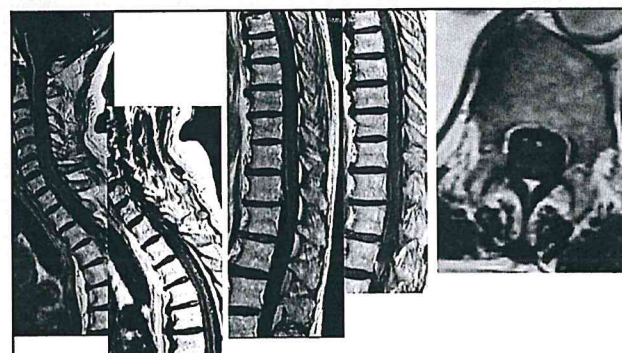

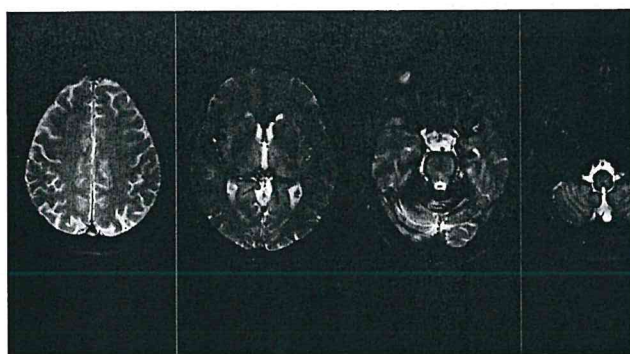

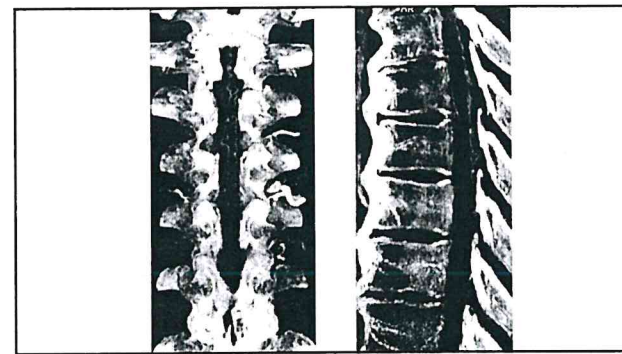

Handwritten notes and signatures at the bottom of the page, including a large 'M' and a signature.

PROVA ESITATIVA N° 2

GABRIELE VINACCI

9/7/21 *Gabriele Vinacci*

A handwritten signature in black ink, featuring a large, sweeping initial 'G' followed by a series of loops and a final vertical stroke. A handwritten mark consisting of a stylized, angular shape, possibly a signature or a symbol, drawn with black ink. A handwritten signature in black ink, featuring a large, stylized initial 'G' followed by a series of loops and a final vertical stroke. A handwritten mark consisting of a stylized, angular shape, possibly a signature or a symbol, drawn with black ink.

CASO 3

Donna di 60 anni con disfagia e tumefazione sinistra al collo



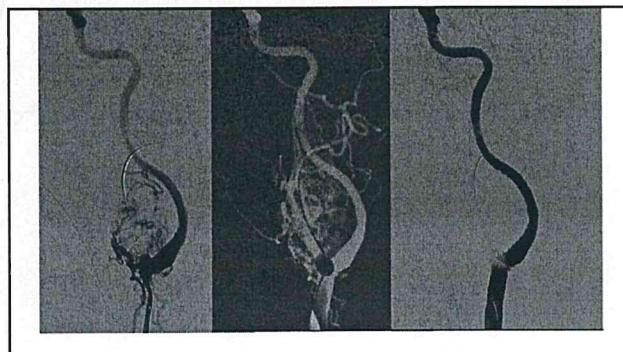

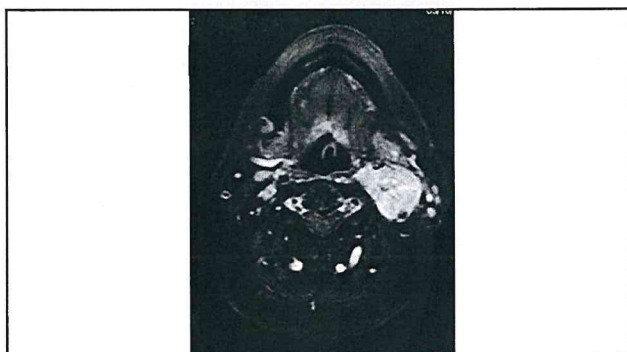

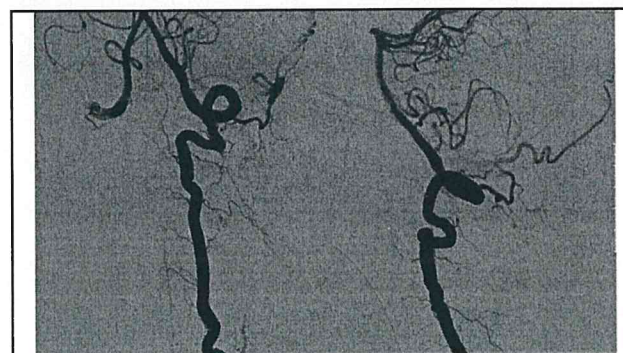

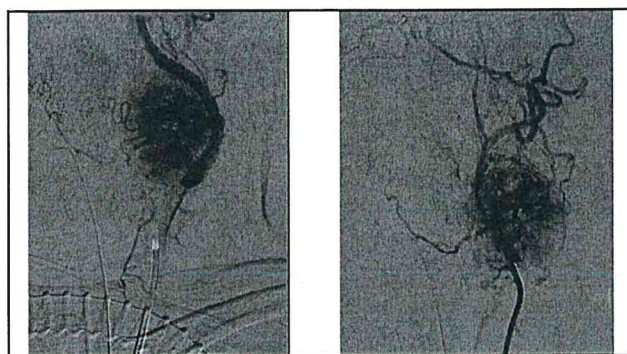

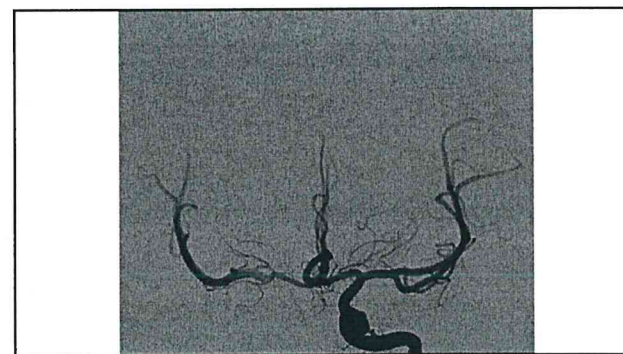

Handwritten signature and initials:   

ITALIA NON ESTIMATO 115

GABRIELE VINACCI

2/7/21

